
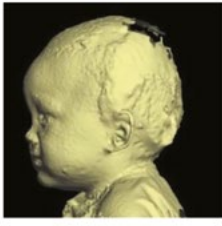
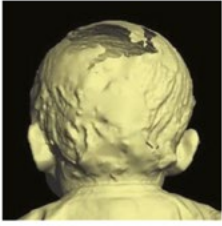
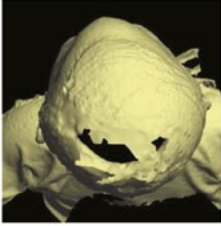


Table 2. Three-dimensional photogrammetry images of the various types of craniosynostosis

	Front	Side	Back	Top
Sagittal synostosis				
Metopic synostosis				
Unicoronal synostosis				
Unilateral lambdoid synostosis				